

1 / 5

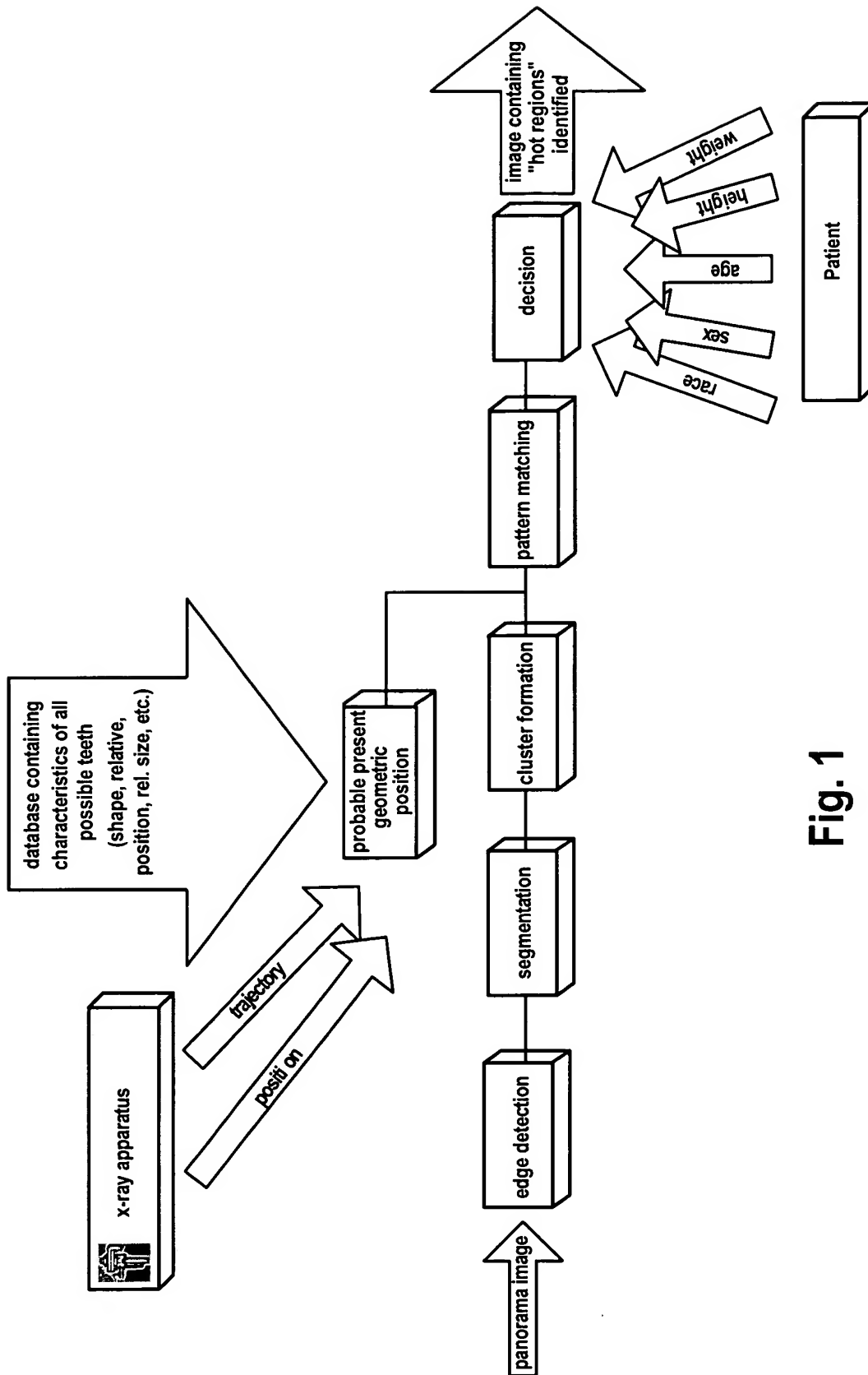

Fig. 1

2 / 5

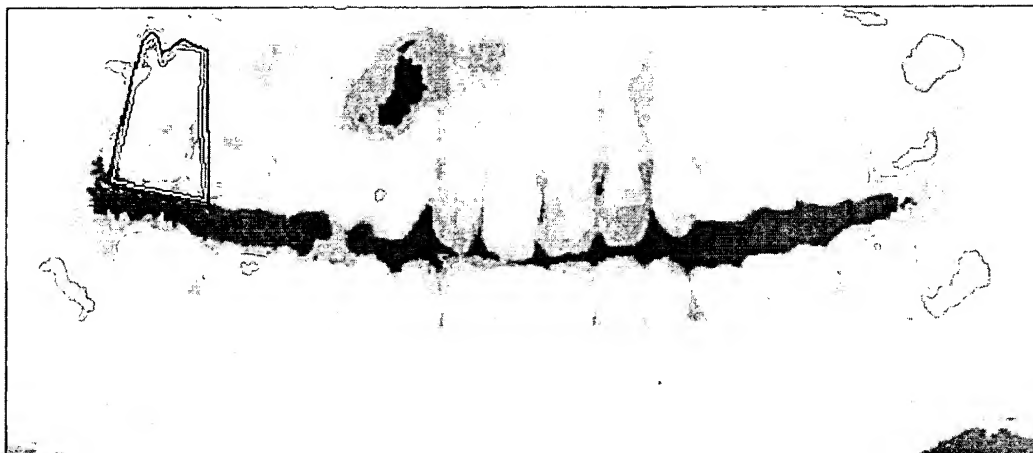

Fig. 2A

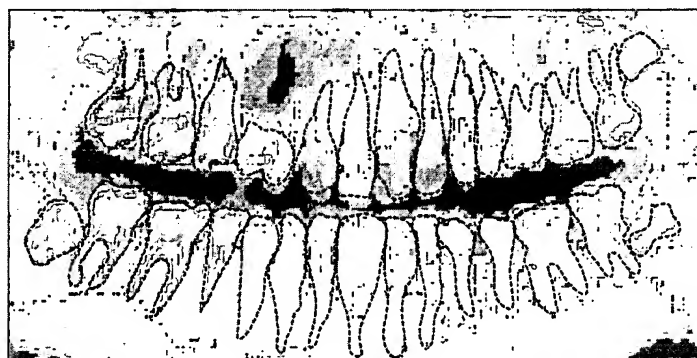

Fig. 2B

3 / 5

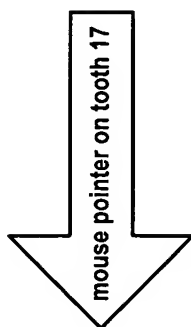

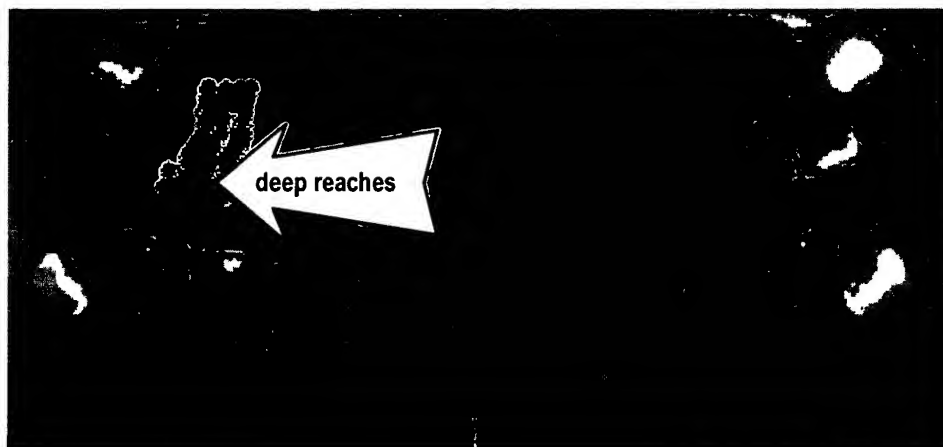

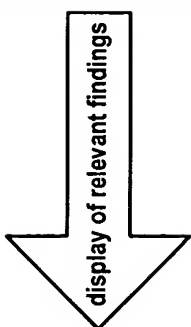

Fig. 3

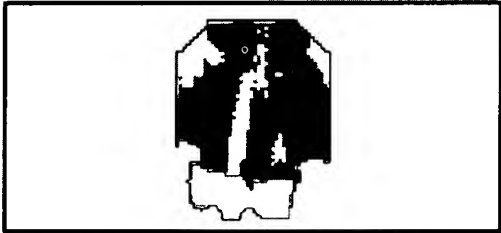
4 / 5

Fig. 4A





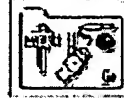
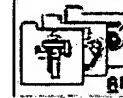
Image selecting

Existing images of type 11XI ☒ Preview























Type	Date	description
11XI	06.04.1999	Implant
11XI	15.02.2001	14:05:41



Select image type to show list

 16  2  1  3  12  25

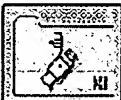
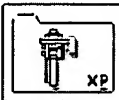
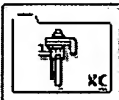
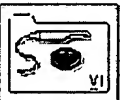
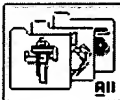





















☐ change of teeth

															
1		2		1		1		2		1		3			
															
3		1		1		2		1		3					

Open last view Select view Abort

5 / 5

Fig. 4B

Image selecting	
Images Type : 11XI	Date of origin : 06.04.1999
Brief discription : <input type="text" value="Implant"/>	Person responsible: Dr. Demo
Diagnosis (right click in diagnosis area / Alt + S for standard findings) <input type="checkbox"/> No diagnosable	
<div>Screwed implant 11. Carious defects on crown margin of 11 with root fracture and Paradontitis apicalis</div>	
Select image type	
<div>    </div>	
<input type="checkbox"/> change of teeth	
<div><div></div><div></div></div>	
<div><div>OK</div><div>Additional information</div><div>Abort</div></div>	